

See discussions, stats, and author profiles for this publication at: <https://www.researchgate.net/publication/334897916>

# Investigating Maternal Brain Alterations in Preeclampsia: the Need for a Multidisciplinary Effort

Article in *Current Hypertension Reports* · September 2019

DOI: 10.1007/s11906-019-0977-0

CITATIONS

0

READS

10

10 authors, including:



**Lina Bergman**

Uppsala University

19 PUBLICATIONS 38 CITATIONS

[SEE PROFILE](#)



**Pablo Torres-Vergara**

University of Concepción

11 PUBLICATIONS 16 CITATIONS

[SEE PROFILE](#)



**Maria Nelander**

Uppsala University

9 PUBLICATIONS 44 CITATIONS

[SEE PROFILE](#)



**José Leon**

University of Bío-Bío

2 PUBLICATIONS 1 CITATION

[SEE PROFILE](#)

Some of the authors of this publication are also working on these related projects:




CONICYT REDI170373 [View project](#)



UdeC col [View project](#)



# Investigating Maternal Brain Alterations in Preeclampsia: the Need for a Multidisciplinary Effort

Lina Bergman<sup>1,2</sup> · Pablo Torres-Vergara<sup>3,4</sup> · Jeffrey Penny<sup>5</sup> · Johan Wikström<sup>6</sup> · Maria Nelander<sup>1</sup> · Jose Leon<sup>4,7</sup> · Mary Tolcher<sup>1</sup> · James M. Roberts<sup>8</sup> · Anna-Karin Wikström<sup>1</sup> · Carlos Escudero<sup>4,7</sup> 

© Springer Science+Business Media, LLC, part of Springer Nature 2019

## Abstract

**Purpose of Review** To provide insight into the mechanisms underlying cerebral pathophysiology and to highlight possible methods for evaluation, screening, and surveillance of cerebral complications in preeclampsia.

**Recent Findings** The pathophysiology of eclampsia remains enigmatic. Animal studies show that the cerebral circulation in pregnancy and preeclampsia might be affected with increased permeability over the blood-brain barrier and altered cerebral blood flow due to impaired cerebral autoregulation. The increased blood pressure cannot be the only underlying cause of eclampsia and cerebral edema, since some cases of eclampsia arise without simultaneous hypertension. Findings from animal studies need to be confirmed in human tissues. Evaluation of brain alterations in preeclampsia and eclampsia is challenging and demands a multidisciplinary collaboration, since no single method can accurately and fully describe how preeclampsia affects the brain.

**Summary** Cerebral complications of preeclampsia are significant factors in maternal morbidity and mortality worldwide. No single method can accurately describe the full picture of how preeclampsia affects the brain vasculature and parenchyma. We recommend an international and multidisciplinary effort not only to overcome the issue of limited sample availability but also to optimize the quality of research.

**Keywords** Preeclampsia · Eclampsia · Brain complications · Blood-brain barrier · Preclinical studies · Biomarkers · Brain imaging

## Abbreviations

BBB Blood-brain barrier  
BP Blood pressure  
CBF Cerebral blood flow

CVR Cerebral vascular resistance  
CSF Cerebrospinal fluid  
GABA Gamma amino butyric acid  
hPSCs Human pluripotent stem cells

This article is part of the Topical Collection on *Preeclampsia*

**Electronic supplementary material** The online version of this article (<https://doi.org/10.1007/s11906-019-0977-0>) contains supplementary material, which is available to authorized users.

✉ Lina Bergman  
lina.bergman@kbh.uu.se

✉ Carlos Escudero  
cescudero@ubiobio.cl

<sup>1</sup> Department of Women's and Children's Health, Uppsala University, Uppsala, Sweden

<sup>2</sup> Center for Clinical Research Dalarna, Falun, Uppsala, Sweden

<sup>3</sup> Pharmacy Department, Faculty of Pharmacy, Universidad de Concepción, Concepción, Chile

<sup>4</sup> Group of Research and Innovation in Vascular Health (GRIVAS Health), Chillán, Chile

<sup>5</sup> Division of Pharmacy and Optometry, School of Health Sciences, Faculty of Biology, Medicine and Health, University of Manchester, Manchester, UK

<sup>6</sup> Department of Radiology, Uppsala University, Uppsala, Sweden

<sup>7</sup> Vascular Physiology Laboratory, Group of Investigation in Tumor Angiogenesis, (LFV-GIANT), Department of Basic Sciences, Faculty of Sciences, Universidad del Bío-Bío, Chillán, Chile

<sup>8</sup> Magee Womens Research Institute, Dept of Obstetrics Gynecology and Reproductive Sciences, Epidemiology and Clinical and Translational Research, University of Pittsburgh, Pittsburgh, PA, USA

|                   |  |
|-------------------|--|
| JAMs              | Junctional adhesion molecules  |
| LPS               | Lipopolysaccharide   |
| MgSO <sub>4</sub> | Magnesium sulfate  |
| MRI               | Magnetic resonance imaging   |
| MRS               | Magnetic resonance spectroscopy                                      |
| H-MRS             | Magnetic resonance spectroscopy focused on hydrogen metabolites      |
| P-MRS             | Magnetic resonance spectroscopy focused on phosphorus metabolites    |
| NfL               | Neurofilament light chain  |
| NSE               | Neuron-specific enolase  |
| PTZ               | Pentylenetetrazole   |
| PRES              | Posterior reversible encephalopathy syndrome                         |
| RUPP              | Reduced uteroplacental perfusion pressure                            |
| RUPP+HC           | Reduced uteroplacental perfusion pressure plus high cholesterol diet |
| S100B             | S100 calcium-binding protein B                                       |
| TEER              | Transendothelial electrical resistance                               |
| WML               | White matter lesions   |

## Introduction

Preeclampsia has classically been characterized by new onset of hypertension and proteinuria after 20 weeks of gestation [1]. However, in several new guidelines, proteinuria is not mandatory for diagnosis if the onset of hypertension is accompanied by other signs of organ impairment including thrombocytopenia, renal insufficiency, impaired liver function, pulmonary edema, fetal growth restriction, or seizures (eclampsia) [2, 3]. The majority of maternal deaths related to preeclampsia can be avoided by providing timely and effective care and delivery to high-risk women [4]. Thus, optimization of health care for women during pregnancy to prevent and treat preeclampsia, both in high- and low-income countries, is a necessary step towards achievement of the Millennium Development Goals [5].

Eclampsia is defined as tonic-clonic seizures in the presence of preeclampsia and in the absence of other underlying causes of seizures [6]. In cases of recurrent seizures, there is a higher risk of severe hypoxia, aspiration pneumonia, maternal injury, and status epilepticus [7]. Although eclampsia has been defined as a severe complication of preeclampsia, it can occur even in the absence of hypertension [8]. Eclampsia occurs in about 1 in 2000 deliveries in high-income countries, while in low- and middle income countries, it is estimated that the incidence of eclampsia varies from 1 in 100 to 1 in 1700 deliveries [9] (Fig. 1).

Currently, there is a gap in knowledge regarding the underlying pathophysiology of preeclampsia and eclampsia. This gap in knowledge impairs the development of tools for the diagnosis and management of women with neurological impairment such as eclampsia or intracerebral edema. Research

within the field has been hampered by (i) the low incidence of eclampsia in high-income countries where most research is conducted; (ii) the fact that preeclampsia is a uniquely human condition; (iii) poor access to imaging techniques for evaluation of maternal brain function; and (iv) the limited applicability of in vitro models.

This review aims to present the current knowledge of preeclampsia and its neurological effects and to highlight the need for a multidisciplinary approach, including utility of pre-clinical models, clinical tools for evaluation, and analyzing the impact of findings from clinical studies, to better understand the pathophysiology of the condition.

## Diagnosis and Treatment of Eclampsia

In pregnant women, there are no imaging criteria or circulating biomarkers to aid in the prediction of eclampsia, and even clinical predictors may have poor predictive ability for eclampsia. The diagnosis can be challenging if the woman is not diagnosed with preeclampsia before onset of seizures or if there are other underlying disorders that can possibly contribute to seizures. In addition, seizures are often unexpected, even in the cases where women present with preeclampsia before onset of eclampsia.

The cornerstones in the treatment of eclampsia are prevention of maternal injury, support of respiratory and cardiovascular function, prevention of recurrent convulsions, and reduction of blood pressure (BP) to a safe range [10]. Systolic BP control is essential in avoiding hemorrhagic stroke and should be kept below 160 mmHg [11, 12]. Treatment with magnesium sulfate (MgSO<sub>4</sub>) is indicated as clinical management for manifest eclampsia to avoid recurrent seizures [13]. In women with eclampsia, MgSO<sub>4</sub> treatment reduces the risk of recurrent fits and maternal death by 59% and 38%, respectively [10]. Furthermore, treatment with MgSO<sub>4</sub> has a protective effect against developing eclampsia, in particular in women with severe preeclampsia or with imminent signs of eclampsia (blurred vision, severe epigastric pain, or headache) [13]. Despite being the drug of choice for preventing eclampsia and maternal death, the mechanism of action of MgSO<sub>4</sub> is not well understood. Suggested mechanisms include reducing blood-brain barrier (BBB) permeability, reducing neuroinflammation, or modulation of gamma amino butyric acid (GABA) receptor activation [14••].

## Cerebral Alterations After Preeclampsia and Eclampsia

Cerebral imaging of women with eclampsia often shows a condition defined as posterior reversible encephalopathy syndrome (PRES), a type of cerebral edema thought to be

**Fig. 1** Incidence of eclampsia worldwide. Figure indicates calculated incidence from literature described in supplementary Table S1. Calculated incidence per 100,000 deliveries



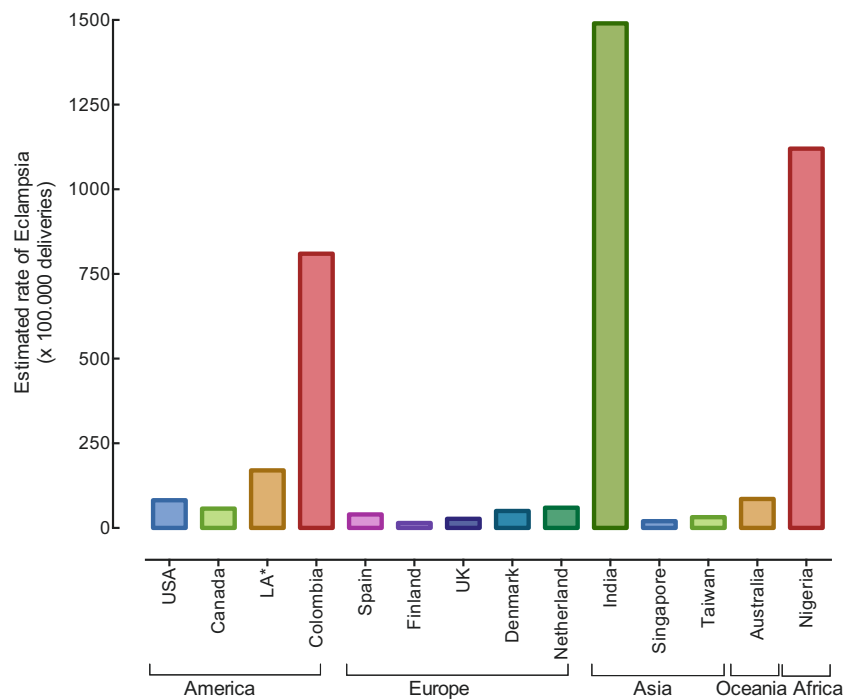

reversible without longterm effects. However, lately, there have been questions about the actual reversibility of the cerebral effects of eclampsia, or severe preeclampsia, since women who have experienced preeclampsia previously are at higher risk of stroke, vascular dementia, epilepsy, and cognitive impairment months to years after pregnancy [11, 15, 16]. Magnetic resonance imaging (MRI) studies have revealed changes in both morphology and function of the brain in women with preeclampsia and eclampsia. For example, women with a previous pregnancy complicated by eclampsia or severe preeclampsia have an increased number of white matter lesions (WML) several years after the event [17, 18]. These lesions are areas of hyperintensity on T2-weighted MRI brain scans that are known to correlate with cognitive decline and dementia [19, 20]. The distribution of WML does not appear to correspond to areas most often affected in PRES, a finding which argues against the notion of a direct causal pathway [21]. A recent study did, however, show reduced gray matter volume in posterior localizations in the brain in women with a history of preeclampsia and current hypertension [22]. In addition, PRES is not always restricted to the posterior regions of the brain but can also be located in the temporal or frontal regions [23•].

Others also report reduced cortical volume or total brain volume in women with a history of preeclampsia [24, 25]. In the study by Mielke et al. [24], women with a history of pregnancy hypertensive disease performed worse in a cognitive test measuring processing speed and had greater brain atrophy compared to women with previous normal pregnancies. These recordings were made decades after the affected

pregnancy, and differences remained statistically significant even after adjustment for traditional cardiovascular risk factors [24]. More recently, a meta-analysis of cognitive function after preeclampsia found a correlation between preeclampsia and later subjective, but not objective, impairment of cognition. However, the authors also stated that high-quality studies are lacking in this field and that most studies did not correct for confounders [26].

## Cerebrovascular Blood Flow in Preeclampsia and Eclampsia

The etiology of eclampsia and cerebral complications in relation to preeclampsia is not well understood, but it is thought to be the result of impaired regulation of cerebrovascular function resulting in mainly vasogenic edema, but also partly cytotoxic edema, predominately in the parieto-occipital regions of the brain. The underlying mechanism might be cerebral vasoconstriction, impaired autoregulation with forced dilatation of cerebral arteries, and/or endothelial dysfunction [8, 27, 28].

Studies employing animal models of preeclampsia have demonstrated that cerebral vasogenic edema is the result of impaired autoregulation of cerebral blood flow and increased BBB permeability [29]. However, since preeclampsia is a condition unique to humans, findings from animal studies with induced preeclampsia can be difficult to interpret and translate to humans.

The original basic concept of the underlying cause of PRES, cerebral vasoconstriction, is based on findings where angiography has shown caliber changes in the cerebral arteries where vasoconstriction was thought to occur in response to hypertension with autoregulatory compensation, resulting in hypoxia, endothelial dysfunction, and subsequent vasogenic and cytotoxic edema [30, 31]. This theory has become less popular in favor for failure of cerebral autoregulation and hyperperfusion, but not abandoned.

Cerebral vascular autoregulation is a physiological mechanism that maintains a relatively constant cerebral blood flow despite changes in cerebral perfusion pressure. The theory proposed to explain the loss of cerebral vascular autoregulation is based on dilation of brain vessels (decrease in cerebral vascular resistance, CVR) instead of vessel constriction, in response to increasing systemic blood pressure. This causes increased cerebral blood flow (CBF), increased pressure on the vessel wall which would in turn causes intracerebral vasogenic edema [32]. However, this process can only occur when the upper limit of the cerebral autoregulation is reached, which is not the case in many women with eclampsia and preeclampsia with PRES [33, 34]. Consequently, the reason why pregnant women, with blood pressures within the normal range of cerebral autoregulation, develop neurological symptoms and/or eclampsia remains unexplained [35]. Some studies have shown that it might be the dynamic cerebral autoregulation (i.e., continuous rapid changes in vessel diameter in response to small changes in systemic blood pressure) that is impaired in preeclampsia. This might be one of the explanations as to why eclampsia can occur at blood pressure levels that are lower than the upper range of cerebral autoregulation [36••].

Thus, at present, our knowledge of the pathophysiology of edema and seizures in preeclampsia is incomplete, and further research is required.

## Endothelial Dysfunction in Preeclampsia

Endothelial dysfunction is a systemic pathological state characterized by the loss of the physiological response of the endothelium to mediators of vasodilation and vasoconstriction derived from both endothelial and non-endothelial origin [37]. This condition has been reported in women with preeclampsia [38] and is thought to be a generalized condition that targets multiple organs, including the brain. In this review, we focus on the importance of brain endothelial cells, a key component of the BBB, in relation to preeclampsia pathophysiology.

The BBB is a complex structure primarily composed of capillary endothelial cells in conjunction with astrocytes, pericytes, and basement membrane. In the BBB, adjacent endothelial cells are tightly associated via intercellular tight junction complexes that restrict paracellular transport, thereby

regulating the cerebral environment [39]. Consequently, disruption of tight junction function results in loss of BBB integrity and subsequent increased permeability.

The key components of intercellular tight junctions are the transmembrane proteins occludin, claudin, and junctional adhesion molecules (JAMs), which form complex strands that govern the permeability characteristics of the paracellular route [40, 41]. In order to maintain this restricted diffusion pathway, tight junctions are linked to the cytoplasmic zonula occludens proteins that provide a structural bridge to the actin cytoskeleton. Furthermore, the phenotype of BBB endothelial cells differs from that of peripheral endothelial cells, since they express higher levels of tight junction proteins, membrane transporters belonging to the ATP-binding cassette and Solute Carrier families, and metabolic enzymes [42–44]. It is this phenotype that is fundamentally responsible for defining the highly restrictive vascular permeability characteristics of the BBB.

Since preeclampsia with cerebral complications may occur in pregnant women with mild hypertension, or even without diagnosis of hypertension [35], it is accepted that circulating factors, probably released from the placenta, may target brain endothelial cells and increase BBB permeability, potentially facilitating the onset of edema and seizures (Fig. 2). In support of this hypothesis, Warrington et al. [45••] reported that pregnant rats with induced placental ischemia demonstrated increased permeability of the cerebral vasculature. Thus, factors released from the ischemic placenta in preeclampsia might sensitize the cerebral vasculature to changes in blood pressure, which might enhance BBB permeability.

Both Cipolla et al. [29] and Johnson et al. [14••] have reported a hypertensive pregnancy-dependent significant increase in BBB permeability to sodium fluorescein (376 Da) in a rat model of severe preeclampsia, while Cipolla and Kraig [29], but not Johnson et al. [14••], also showed increased permeability of Texas red dextran (70 kDa). The increased BBB permeability in this model may be associated with tight junction disruption, but no direct evidence has yet been reported. Furthermore, rat studies investigating the effect of preeclampsia on brain physiology postpartum report that decreased expression of the tight junction protein occludin in the posterior cortex was associated with edema [46].

Several reports have described a change in circulating concentrations of cytokines in women who developed preeclampsia, i.e., higher proinflammatory and lower anti-inflammatory concentrations compared to normal pregnancies [47, 48]. However, little is known about circulating concentrations of these cytokines in women who experienced brain complications such as eclampsia, although circulating TNF- $\alpha$  may contribute to cerebral edema by increasing BBB permeability [49]. Furthermore, in *in vitro* studies, the increase in BBB permeability by plasma from women with preeclampsia could be prevented by inhibition of vascular endothelial growth

**Fig. 2** Current concept of the pathophysiology of brain alterations in preeclampsia and eclampsia. **(a)** We propose a communication between placenta and maternal brain. **(b)** The ischemic placenta releases harmful substances, including exosomes, into the maternal circulation, which in turn reach brain endothelial cells generating damage in the blood-brain barrier. **(c)** Increased brain endothelial permeability will impair the function of brain parenchyma



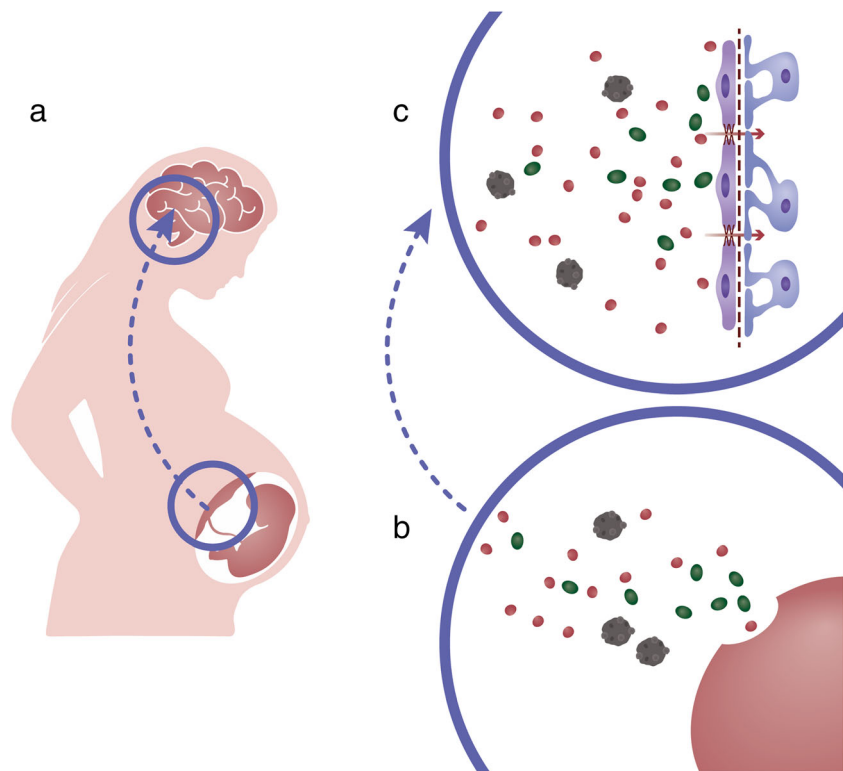

factor signaling [50••]. Future studies should focus on the impact of the increased inflammatory state on the brain vasculature in preeclampsia.

## Evaluation of Brain Function in Women with Preeclampsia or Eclampsia

### Preclinical Models

#### Animal Models

Cerebral complications in preeclampsia are difficult to simulate in *in vivo* models. Classical models for preeclampsia such as the reduced uteroplacental perfusion pressure (RUPP) model have been combined with high cholesterol diet (RUPP+HC) in order to mimic severe preeclampsia [14••]. This RUPP+HC model results in high BP and reduced placental and pup weights. To evaluate eclampsia in this RUPP+HC model, seizures are induced by administration of the neuroexcitatory agent pentylenetetrazole (PTZ). In one study, seizure threshold to PTZ was decreased, indicating that preeclampsia had a harmful effect on the brain. Furthermore, in the same RUPP+HC model, a lower percentage water content in the posterior cerebral cortex, high *in vivo* BBB permeability to sodium fluorescein, and high microglia activation were demonstrated in RUPP+HC rats compared to late pregnant controls [14••].

The latter study also showed administration of  $\text{MgSO}_4$  reversed the above effects.

More recently, another rat model of eclampsia, based on administration of lipopolysaccharide (LPS) plus PTZ to pregnant rats, has been validated by different groups [14••, 51, 52]. This model demonstrates not only preeclampsia-like syndrome plus seizures, but also neuroinflammation, brain edema, and high levels of proinflammatory cytokines in peripheral blood and in cerebrospinal fluid. These abnormalities can be prevented by  $\text{MgSO}_4$ . Interestingly, placental ischemia hastened the onset of seizures compared to pregnant controls but had no effect on seizure duration. Other available rat models of hypertension in pregnancy have not been used in studies of maternal brain alteration.

Despite validation of available eclampsia models, rat models have limited applicability in terms of defining whether the brain regions affected in rodents correspond to the affected areas in human. In addition, since preeclampsia is a uniquely human condition, an animal model can never truly reflect the effects of preeclampsia on the human brain. Consequently, there is a need for more studies to better understand how cerebral complications arise during severe preeclampsia [29].

#### In Vitro Models

Since the preeclampsia-associated modulation of BBB permeability is a multifactorial phenomenon involving alterations in the restrictive characteristics of tight junction complexes and



intracellular signaling events, in vitro models of the BBB can prove useful in characterizing these alterations. Ideally, the models should be functionally reproducible, retaining key characteristics of the in vivo BBB, including high transendothelial electrical resistance (TEER), low permeability, and expression of functional receptors and associated signaling and endocytotic pathways, ATP-binding cassette transporters, Solute Carrier transporters, and tight junction proteins. A summary of the available models is presented in Table 1.

There is very rarely healthy human brain tissue available to generate BBB due to obvious ethical issues. However, primary human brain endothelial cells are commercially available. Immortalized cell lines are an alternative to primary cell cultures, although immortalization has a negative impact on normal cell physiology. Of all the human-based models [53, 54], the hCMEC/d3 cell line has consistently proved to be the most reliable in terms of phenotype and relevance to studying BBB function [55–57], while in recent years, the use of human

pluripotent stem cells (hPSCs) for developing in vitro models of the human BBB appears to be extremely promising [58].

Animal-derived BBB models have obvious advantages over human-based models in terms of tissue availability and versatility, and brain tissue from rodents has been widely employed. More robust BBB models, based on bovine and porcine primary endothelial cells, demonstrate high TEER [59•, 60–63] low permeability of small tracer molecules [59•, 60, 61, 63], expression of phenotypical proteins [59•, 62, 64•, 65], and responsiveness to endogenous mediators and xenobiotics [66, 67]. In vitro BBB models have also been generated using immortalized rodent, bovine, and porcine endothelial cell lines, which can express tight junction proteins and functionally active BBB transporters [54, 68–72].

All in vitro model systems have limitations (Table 1), and the major considerations when employing in vitro BBB models are optimization of culture conditions and the use of more complex co-culture systems to maintain, or enhance, the in vivo BBB phenotype. These considerations will help create a reliable and reproducible model system in which to study BBB function.

**Table 1** Features of in vitro blood-brain barrier models

| Model            | Advantages   | Disadvantages  |
|------------------|--|--|
| Primary cultures | <i>All models</i><br>- Retain a phenotype similar to the in vivo barrier.<br>- Use of co-cultures and supplements can improve the phenotype. | <i>All models</i><br>- Ethical concerns regarding the source of tissue.<br>- Time-consuming and resource-intensive |
| Murine           | <i>Bovine and porcine-based models</i>   | <i>Rodent-based models</i>   |
| Rat              | - Less animals required than for rodent-based systems.   | - Require large numbers of animals for sufficient tissue.  |
| Bovine           | - Isolation procedures provide high yields.  | - Isolation procedures provide low yields.   |
| Porcine          | - Appropriate for permeability studies   | <i>Human-based models</i>  |
| Human            | <i>Human-based models</i><br>- Use of hPSC could provide more relevant models.   | - Poor availability of human tissue.<br>- hPSC-based models are promising, but need development.                   |
| Cell lines       |  |  |
| Murine           | <i>All models</i>  | <i>All models</i>  |
| b. END3,         | - Less expensive than primary cultures   | - Loss of phenotype  |
| cEND,            | - Faster and easier to generate than models comprised of primary cells   | - Use of supplements and co-cultures do not always improve their relevance   |
| cerebEN-D        | - Highly reproducible results obtained   | - Most cell lines are not suitable for permeability studies  |
| Rat              | <i>Human-based models</i>  |  |
| RBE4,            | - Better represent human BBB phenotype than do other models  |  |
| GPNT             |  |  |
| Porcine          |  |  |
| PBMEC1/2         |  |  |
| Human            |  |  |
| hCMEC/d3,        |  |  |
| BB19,            |  |  |
| ECV304           |  |  |

References within the manuscript

## Clinical Studies

### Brain Imaging in Preeclampsia

Brain imaging is the gold standard for analysis of brain alterations during severe preeclampsia. These are summarized in Table 2.

### Transcranial Doppler

Transcranial Doppler ultrasound is a non-invasive technique that can be utilized to measure cerebral blood flow. The middle cerebral artery is the most commonly studied vessel due to the ease of access via the temporal window. Transcranial Doppler has been used for assessment of cerebrovascular function in clinical settings, including vasospasm in subarachnoid hemorrhage and stroke. In Transcranial Doppler studies of the middle cerebral artery, cerebral perfusion pressure has been shown to be increased in women with preeclampsia compared to normal pregnant women [36, 73, 74]. Consequently, Belfort et al. proposed that elevated cerebral perfusion pressure may contribute to the pathophysiology of vasogenic edema and hypertensive encephalopathy in preeclampsia/eclampsia [75].

Dynamic cerebral autoregulation, the ability of vessels to respond to subtle changes in systemic blood pressure by contracting or dilating has been studied in normal pregnancies and in pregnancies complicated by hypertensive disorders, using a combination of Transcranial Doppler, continuous non-invasive blood pressure monitoring, and continuous end-tidal CO<sub>2</sub> monitoring [76].

**Table 2** Features of clinical approaches for studying cerebral complications in preeclampsia

|                                 | Advantages  | Disadvantages  |
|---------------------------------|---|--|
| MR technique                    |   |  |
| Magnetic resonance imaging      | <i>All models</i><br>-Non-invasive<br>-Not operator dependent<br>-Evaluated in eclampsia  | <i>All models</i><br>-Requires stable patient to perform examination   |
| Magnetic resonance spectroscopy | <i>Magnetic resonance imaging</i><br>-Whole-brain coverage<br>-High soft tissue contrast<br>-Vasogenic and cytotoxic edema<br>-Flow<br>-Perfusion<br>-Cortical activation<br>-Cortical networks<br>-White matter integrity<br>-Volumetric studies<br><i>Magnetic resonance spectroscopy</i><br>-Metabolic information             | -Long acquisition time<br>-Contraindicated for patients with claustrophobia<br>-Might not be accessible in low-income settings<br><i>Magnetic resonance imaging</i><br>-No metabolic information<br><i>Magnetic resonance spectroscopy</i><br>-Poor spatial resolution                       |
| Cerebral Doppler                |   |  |
| Cerebral perfusion pressure     | <i>All models</i><br>-Non-invasive<br>-Bedside examination  | <i>All models</i><br>-Operator dependent<br>-Learning curve to obtain transcranial window  |
| Dynamic cerebral autoregulation | <i>Cerebral perfusion pressure</i><br>-Short acquisition time<br>-Can be repeated before/after treatment<br><i>Dynamic cerebral autoregulation</i><br>-Evaluates the response of blood vessels response to continuous systemic blood pressure changes, does not rely on absolute blood pressure levels                            | -Might not be accessible in low-income settings<br>-Not evaluated in eclampsia<br><i>Cerebral perfusion pressure</i><br>-Diverging results between studies<br><i>Dynamic cerebral autoregulation</i><br>-Long acquisition time<br>-Requires software for reading, not commercially available |
| Cerebral biomarkers             |   |  |
| S100B                           | <i>All models</i>   | <i>All models</i>  |
| Neuron-specific enolase         | -Easily accessible<br>-Not operator dependent   | -Might not be accessible in low-income settings  |
| Neurofilament light chain tau   | <i>S100B</i><br>-Astrocytic origin, located at the blood-brain barrier interface<br>-Have been shown to reflect blood brain barrier injury<br><i>Neuron-specific enolase</i><br>-Reflects neuronal injury<br><i>Neurofilament light chain and tau</i><br>-Reflects axonal injury<br>-Promising biomarkers in degenerative disease | -Not evaluated in eclampsia<br>-Not exclusive origin in the central nervous system<br><i>S100B</i><br>-Also found in adipose tissue<br><i>Neuron-specific enolase</i><br>-Found in red blood cells—sensitive for hemolysis   |

**Table 2** (continued)

|                             | Advantages  | Disadvantages   |
|-----------------------------|---|---|
|                             |   | - Not certain to reflect blood-brain barrier injury<br><i>Neurofilament light chain and tau</i><br>- Not certain to reflect blood-brain barrier injury<br>- Also found in adipose and soft tissue |
| Clinical signs and symptoms |   |   |
| Neurological symptoms       | <i>All models</i><br>-Easily accessible   | <i>All models</i><br>-Poor predictive values  |
| Vital parameters            | -Accessible in low-resource settings<br>-Non-invasive<br><i>Neurological symptoms</i><br>-Used in clinical practice<br><i>Vital parameters</i><br>-Used in clinical practice<br>-Not operator dependent | -Mostly studied retrospectively<br><i>Neurological symptoms</i><br>-Operator dependent<br><i>Vital parameters</i><br>-Not evaluated for adverse cerebral outcomes                                 |

References within the manuscript

Women with preeclampsia have been shown to have impaired dynamic autoregulation compared to women with a normal pregnancy and, interestingly, this impairment does not correlate to higher systemic blood pressure [36••]. A possible mechanism is that elevated cerebral perfusion pressure and/or impaired dynamic autoregulation may lead to disruption of the endothelium and microstructure of the cerebral vasculature (barotrauma) and result in cerebral edema and hemorrhage.

Compared to the gold standard of angiography, Transcranial Doppler offers the advantage of decreased expense and lack of radiation exposure. Limitations of Transcranial Doppler include the dependence on the operator for the handheld technique and anatomic variations including inadequate acoustic windows. Most studies evaluating cerebral blood flow in preeclampsia/eclampsia have focused on sonation of the middle cerebral artery. However, since most cerebral pathology in preeclampsia/eclampsia involves the posterior cerebral circulation (visual disturbances, cortical blindness, and posterior reversible encephalopathy), future studies should evaluate the posterior cerebral circulation. Studies monitoring cerebral perfusion pressure and dynamic cerebral autoregulation in both eclampsia and preeclampsia are lacking, and more efforts are required to determine the influence of these parameters on cerebral complications.



## Magnetic Resonance Imaging

Magnetic resonance imaging (MRI) produces very high contrast images of soft tissue, making it the method of choice for imaging the brain and spinal cord. In the context of preeclampsia, MRI can prove useful for detecting increases in water content, e.g., due to gliosis or vasogenic edema and has been used for estimation of white matter lesion burden, for detection of the PRES, and for cortical volume assessments (Fig. 3).

Besides morphology, MRI can be used for investigations of physiology and metabolism. With a diffusion weighted sequence (diffusion weighted imaging), it is possible to differentiate vasogenic and cytotoxic edema. Blood flow and flow velocity can be measured with phase contrast MR technique [77]. Although various contrast agent-based techniques are used for assessment of tissue perfusion, they cannot be used in pregnancy. There are however newer MR perfusion techniques that do not employ contrast agents, namely arterial spin labeling [78] and intravoxel incoherent motion [79], and intravoxel incoherent motion studies report reduced perfusion in a part of the basal ganglia in women with preeclampsia [80].

Tissue metabolism can be investigated with MR spectroscopy, most often focusing on hydrogen metabolites (H-MRS) [81], but also on phosphorus metabolites (P-MRS) [82] and a P-MRS study reports a reduction in cerebral magnesium levels of the brain in women with preeclampsia [83]. Using H-MRS, changes in osmolytes were detected in the brains of women with preeclampsia [84, 85], suggesting that brain and plasma osmolality may play a role in the cerebral edema associated with preeclampsia and eclampsia. To date, the MR spectroscopy technique has rarely been used in women with eclampsia [86].

Disadvantages with MRI include that it is not as available as ultrasound or CT, examination times are longer, cost is higher, thereby making it difficult to examine critically ill patients.

## Cerebral Biomarkers

In preeclampsia, four cerebral biomarkers have been investigated in the setting of brain alterations: (1) S100B (10.7 kDa monomer; 21 kDa homodimer) from astroglial cells; (2) neuron specific enolase (NSE) (47 kDa) from neurons; (3) neurofilament light chain (NfL) (68 kDa); and (4) tau (six isoforms, 36.8–45.9 kDa) from axons. Among these, S100B has been most studied. If these centrally derived biomarkers, when detected peripherally, are proven to have a high accuracy in diagnosing cerebral complications at onset or before onset, they could be used to predict or diagnose cerebral complications in preeclampsia.

However, in terms of applicability in the clinical setting, there is still a large gap in knowledge about the utility of circulating cerebral biomarkers in the prediction and diagnosis of cerebral complications in preeclampsia. Most studies have evaluated women with preeclampsia without cerebral complications. Prospective studies investigating women with cerebral complications in preeclampsia, such as cerebral edema and/or eclampsia, are needed to verify the accuracy of these biomarkers.

The possible advantage of analyzing circulating biomarkers is that women with cerebral complications, or manifest cerebral signs, could be evaluated and treated according to their risk of complications. This would facilitate allocation of treatment such as magnesium sulfate, decision about delivery, and allocation to the right level of care. Briefly, we will analyze current available biomarkers in the next sections.



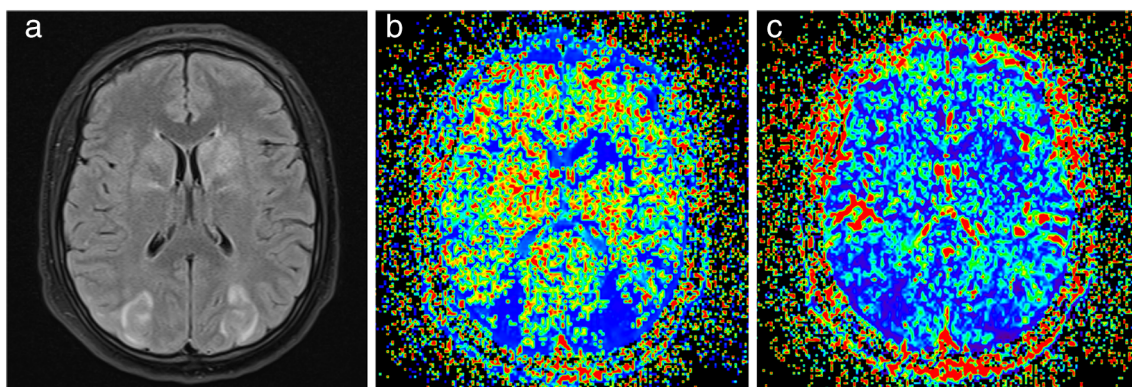

**Fig. 3** Magnetic resonance images of woman with eclampsia. FLAIR sequence (a) shows high signal intensity changes compatible with posterior encephalopathy syndrome (PRES) in bilateral parieto-occipital areas as well as in bilateral basal ganglia. Intravoxel incoherent motion (IVIM) images show reduced fast diffusion ( $D^*$ ), indicating reduced

blood flow velocity (b) and reduced perfusion fraction (f) indicating reduced blood volume (c). Changes are more obvious in  $D^*$  image. The findings support hypoperfusion in areas corresponding to the PRES findings

### S100B in Preeclampsia

Since S100B is produced by astroglial cells, and in particular in the end-feet surrounding the neurovascular unit, and it is thought that S100B might enter the blood stream after an isolated BBB injury, even without injury to the brain parenchyma [87]. This is supported by studies examining the loss of BBB integrity in pharmacological studies of drugs directed to the brain [88].

Increased plasma levels of S100B have been reported in women with eclampsia [89], while women with severe preeclampsia had higher plasma levels of S100B compared to women with mild disease [90]. Also, increased plasma concentrations of S100B were correlated with visual disturbances among women with preeclampsia [91] or with cerebral symptoms [92]. Therefore, S100B seems to be a promising blood-based biomarker for cerebral impairment in preeclampsia.

### Neuron-Specific Enolase in Preeclampsia

Neuron-specific enolase (NSE) is found in neurons, red blood cells, and in the neuroendocrine system. NSE in combination with clinical parameters has been recommended as neurologic prognostication in patients with cardiac arrest and hypoxic ischemic encephalopathy [93].

Little information is available on these markers in preeclampsia. Two studies report that plasma concentrations of NSE were increased in late pregnancy in women developing preeclampsia [94] and that plasma concentrations of NSE were still increased 1 year after delivery in women who had preeclampsia compared to healthy controls [95].

### NfL and Tau in Preeclampsia

Neurofilament light chain (NfL) and tau are axonal proteins used as biomarkers for neurodegenerative disease. NfL is released into the cerebrospinal fluid (CSF) and subsequently peripheral blood and might be useful to rule out intracranial pathology in patients with traumatic brain injury [96]. Serum concentrations of tau have been proven to predict 6 months cerebral outcome after cardiac arrest in a pilot study [97]. Two studies have shown that concentrations of NfL are increased at the end of pregnancy but before onset of disease in women developing preeclampsia [98, 99] and one of these studies also showed that tau was increased before onset of disease [99].

## Concluding Remarks

Evaluation of brain alterations in preeclampsia and eclampsia is challenging and demands collaboration between experts in the laboratory, imaging specialties, and in the clinical setting.

No single method can accurately describe the full picture of how preeclampsia affects the brain vasculature and parenchyma since there are sources of error no matter which method is employed.

Also, different mechanisms of pathophysiology have been reported, and evidence has been hard to pool since studies usually report findings from only one modality. If a combination of peripheral biomarkers, cerebral imaging, and in vitro studies support the same findings, this will strengthen the validity of the results (Fig. 4). In future research in preeclampsia and eclampsia, the above methods of evaluation of cerebrovascular alterations should be combined and outcomes should be focused on both short- and long-term cerebral complications such as eclampsia, PRES, impaired cognitive function and stroke. If women could be objectively identified as low or high risk of cerebral complications, treatment and support could be directed to the women at highest risk. In terms of prevention, identification of a biomarker that accurately reflects the risks of eclampsia and other preeclampsia-associated severe cerebral complications, as well as brain alterations later in life after a pregnancy complicated by preeclampsia, is highly desirable. However, eclampsia is a severe, but rare condition. We recommend an international effort to



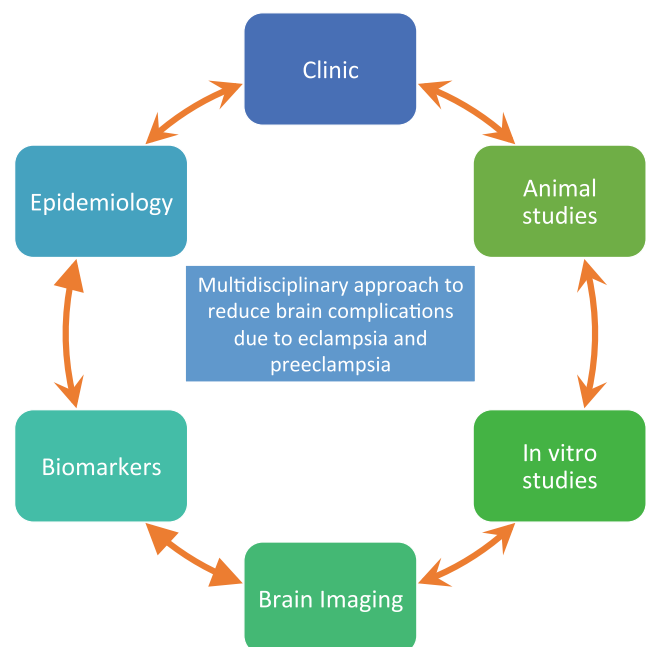

**Fig. 4** Approach to the study of brain alterations in preeclampsia and eclampsia from bench to bedside. There is a need to develop multidisciplinary approaches to better understand the pathophysiology of brain alterations associated with preeclampsia and eclampsia. Among others, we have summarized the necessity for further improvements in clinical management, epidemiological studies, brain imaging tools, development of prevention strategies such as use of biomarkers and further preclinical research, including in vitro and animal model studies. This multidisciplinary approach will result in an iterative process leading to advancement of knowledge in the preeclampsia cerebral vascular field and will help reduce fetomaternal complications due to brain alterations

overcome the issue of limited sample availability, and a translational research approach to optimize the quality of research. Cerebral complications of preeclampsia are a significant factor in maternal morbidity and mortality worldwide. To reach the 5th WHO sustainable development goal for decreased maternal mortality, there is undoubtedly a need for a multidisciplinary effort to gain increased knowledge of brain vascular alterations in preeclampsia.

**Acknowledgments** The authors would like to thank Emily Gatu for her editorial assistance and the researchers belonging to GRIVAS health for their valuable input.

**Funding Disclose** This manuscript was supported by Conicyt grant RED1170373. CE is supported by DIUBB 184309 4/R.

**Authors' Roles** CE and LB: designed and wrote the manuscript. All co-authors included their respective sections according to expertise. JMR, AKW, and JP contributed to the writing of the manuscript and provided a critical revision of its contents. All co-authors approved the final version of this manuscript.

## Compliance with Ethical Standards

**Conflict of Interest** The authors declare no conflicts of interest relevant to this manuscript.

**Human and Animal Rights and Informed Consent** This article does not contain any studies with human or animal subjects performed by any of the authors.

## References

Papers of particular interest, published recently, have been highlighted as:

- Of importance
- Of major importance

1. Brown MA, Lindheimer MD, de Swiet M, Assche AV, Moutquin J-M. The classification and diagnosis of the hypertensive disorders of pregnancy: statement from the International Society for the Study of Hypertension in Pregnancy (ISSHP). *Hypertens Pregnancy*. 2001;20:ix–xiv. <https://doi.org/10.3109/10641950109152635>.
2. ACOG TFoHiP. Hypertension in pregnancy. Washington: 2013.
3. Brown MA, Magee LA, Kenny LC, Karumanchi SA, McCarthy FP, Saito S, et al. The hypertensive disorders of pregnancy: ISSHP classification, diagnosis & management recommendations for international practice. *Pregnancy Hypertens*. 2018;13:291–310. <https://doi.org/10.1016/j.preghy.2018.05.004>.
4. Campbell OM, Graham WJ. Strategies for reducing maternal mortality: getting on with what works. *Lancet*. 2006;368:1284–99. [https://doi.org/10.1016/S0140-6736\(06\)69381-1](https://doi.org/10.1016/S0140-6736(06)69381-1).
5. Say L, Chou D, Gemmill A, Tunçalp O, Moller AB, Daniels J, et al. Global causes of maternal death: a WHO systematic analysis. *Lancet Glob Health*. 2014;2(6):e323–33. [https://doi.org/10.1016/S2214-109X\(14\)70227-X](https://doi.org/10.1016/S2214-109X(14)70227-X).
6. Mol BWJ, Roberts CT, Thangaratinam S, Magee LA, de Groot CJM, Hofmeyr GJ. Pre-eclampsia. *Lancet*. 2016;387:999–1011. [https://doi.org/10.1016/S0140-6736\(15\)00070-7](https://doi.org/10.1016/S0140-6736(15)00070-7).
7. Sibai BM. Magnesium sulfate prophylaxis in preeclampsia: lessons learned from recent trials. *Am J Obstet Gynecol*. 2004;190:1520–6. <https://doi.org/10.1016/j.ajog.2003.12.057>.
8. Sibai B, Dekker G, Kupferminc M. Pre-eclampsia. *Lancet*. 2005;365(9461):785–99. [https://doi.org/10.1016/S0140-6736\(05\)17987-2](https://doi.org/10.1016/S0140-6736(05)17987-2).
9. Duley L. The global impact of pre-eclampsia and eclampsia. *Semin Perinatol*. 2009;33(3):130–7. <https://doi.org/10.1053/j.semperi.2009.02.010>.
10. Sibai BM. Diagnosis, prevention, and management of eclampsia. *Obstet Gynecol*. 2005;105(2):402–10.
11. Basit S, Wohlfahrt J, Boyd HA. Pre-eclampsia and risk of dementia later in life: nationwide cohort study. *Bmj*. 2018;k4109. <https://doi.org/10.1136/bmj.k4109>.
12. Brussé I, Duvekot J, Jongerling J, Steegers E, De Koning I. Impaired maternal cognitive functioning after pregnancies complicated by severe pre-eclampsia: a pilot case-control study. *Acta Obstet Gynecol Scand*. 2008;87:408–12. <https://doi.org/10.1080/00016340801915127>.
13. Duley L. Do women with pre-eclampsia, and their babies, benefit from magnesium sulphate? The magpie trial: a randomised placebo-controlled trial. *Lancet*. 2002;359:1877–90. [https://doi.org/10.1016/S0140-6736\(02\)08778-0](https://doi.org/10.1016/S0140-6736(02)08778-0).
14. Johnson AC, Tremble SM, Chan SL, Moseley J, LaMarca B, Nagle KJ, et al. Magnesium sulfate treatment reverses seizure susceptibility and decreases neuroinflammation in a rat model of severe pre-eclampsia. *PLoS One*. 2014;9(11):e113670. <https://doi.org/10.1371/journal.pone.0113670> **One of the few animal models for cerebral injury and blood brain barrier alteration in preeclampsia.**
15. Andolf EG, Sydsjö GC, Bladh MK, Berg G, Sharma S. Hypertensive disorders in pregnancy and later dementia: a Swedish National Register Study. *Acta Obstet Gynecol Scand*. 2017;96(4):464–71. <https://doi.org/10.1111/aogs.13096>.
16. Nerenberg KA, Park AL, Vigod SN, Saposnik G, Berger H, Hladunewich MA, et al. Long-term risk of a seizure disorder after eclampsia. *Obstet Gynecol*. 2017;130(6):1327–33. <https://doi.org/10.1097/AOG.0000000000002364>.
17. Aukes AM, De Groot JC, Wiegman MJ, Aarnoudse JG, Sanwiskarja GS, Zeeman GG. Long-term cerebral imaging after pre-eclampsia. *BJOG*. 2012;119(9):1117–22. <https://doi.org/10.1111/j.1471-0528.2012.03406.x>.
18. Aukes AM, de Groot JC, Aarnoudse JG, Zeeman GG. Brain lesions several years after eclampsia. *Am J Obstet Gynecol*. 2009;200(5):504 e1–5. [https://doi.org/10.1016/j.ajog.2008.12.033S0002-9378\(08\)02439-3](https://doi.org/10.1016/j.ajog.2008.12.033S0002-9378(08)02439-3).
19. Enzinger C, Fazekas F, Ropele S, Schmidt R. Progression of cerebral white matter lesions - clinical and radiological considerations. *J Neurol Sci*. 2007;257:5–10. <https://doi.org/10.1016/j.jns.2007.01.018>.
20. Prins ND vDE, den Heijer T, et al. Cerebral white matter lesions and the risk of dementia. *Arch Neurol*. 2004;61:1531–4.
21. Wiegman MJ, Zeeman GG, Aukes AM, Bolte AC, Faas MM, Aarnoudse JG, et al. Regional distribution of cerebral white matter lesions years after preeclampsia and eclampsia. *Obstet Gynecol*. 2014;123(4):790–5. <https://doi.org/10.1097/AOG.0000000000000162>.
22. Raman MR, Tosakulwong N, Zuk SM, Senjem ML, White WM, Fields JA, et al. Influence of preeclampsia and late-life hypertension on MRI measures of cortical atrophy. *J Hypertens*. 2017;35:2479–85. <https://doi.org/10.1097/HJH.0000000000001492>.
23. Brewer J, Owens MY, Wallace K, Reeves AA, Morris R, Khan M, et al. Posterior reversible encephalopathy syndrome in 46 of 47 patients with eclampsia. *Am J Obstet Gynecol*. 2013;208(6):468 e1–6. <https://doi.org/10.1016/j.ajog.2013.02.015> **One of the largest studies characterizing cerebral edema in eclampsia.**



24. Mielke MM, Milic NM, Weissgerber TL, White WM, Kantarci K, Mosley TH, et al. Impaired cognition and brain atrophy decades after hypertensive pregnancy disorders. *Circ Cardiovasc Qual Outcomes*. 2016;9:S70–S6. <https://doi.org/10.1161/CIRCOUTCOMES.115.002461>.
25. Siepmann T, Boardman H, Bilderbeck A, Griffanti L, Kenworthy Y, Zwager C, et al. Long-term cerebral white and gray matter changes after preeclampsia. *Neurology*. 2017;88:1256–64. <https://doi.org/10.1212/WNL.0000000000003765>.
26. Elharram M, Dayan N, Kaur A, Landry T, Pilote L. Long-term cognitive impairment after preeclampsia: a systematic review and meta-analysis. *Obstet Gynecol*. 2018;132(2):355–64. <https://doi.org/10.1097/AOG.0000000000002686>.
27. Cipolla MJ. Cerebrovascular function in pregnancy and eclampsia. *Hypertension*. 2007;50:14–24. <https://doi.org/10.1161/HYPERTENSIONAHA.106.079442>.
28. Johnson AC, Nagle KJ, Tremble SM, Cipolla MJ. The contribution of normal pregnancy to eclampsia. *PLoS One*. 2015;10(7):e0133953. <https://doi.org/10.1371/journal.pone.0133953>.
29. Cipolla MJ, Kraig RP. Seizures in women with preeclampsia: mechanisms and management. *Fetal Matern Med Rev*. 2011;22(2):91–108. <https://doi.org/10.1017/S0965539511000040>.
30. Coughlin WF, McMurdo SK, Reeves T. MR imaging of postpartum cortical blindness. *J Comput Assist Tomogr*. 1989;13(4):572–6.
31. Trommer BL, Homer D, Mikhael MA. Cerebral vasospasm and eclampsia. *Stroke*. 1988;19(3):326–9.
32. Busija DW, Heistad DD. Factors involved in the physiological regulation of the cerebral circulation. *Rev Physiol Biochem Pharmacol*. 1984;101:161–211.
33. Donaldson JO. Eclamptic hypertensive encephalopathy. *Semin Neurol*. 1988;8:230–3. <https://doi.org/10.1055/s-2008-1041383>.
34. Zeeman GG, Cipolla MJ, Cunningham FG. Cerebrovascular (patho)physiology in preeclampsia/eclampsia. Chesley's *Hypertensive Disorders in Pregnancy*. 2009:227–47. <https://doi.org/10.1016/B978-0-12-374213-1.00013-6>.
35. Aagaard-Tillery KM, Belfort MA. Eclampsia: morbidity, mortality, and management. *Clin Obstet Gynecol*. 2005;48:12–23. <https://doi.org/10.1097/01.grf.0000153882.58132.ba>.
36. van Veen TR, Panerai RB, Haeri S, Griffioen AC, Zeeman GG, Belfort MA. Cerebral autoregulation in normal pregnancy and preeclampsia. *Obstet Gynecol*. 2013;122:1064–9. <https://doi.org/10.1097/AOG.0b013e3182a93fb5> **The first study to describe the dynamic cerebral autoregulation in preeclampsia.**
37. Brunner H, Cockcroft JR, Deanfield J, Donald A, Ferrannini E, Halcox J, et al. Endothelial function and dysfunction. Part II: association with cardiovascular risk factors and diseases. A statement by the Working Group on Endothelins and Endothelial Factors of the European Society of Hypertension. *J Hypertens*. 2005;23(2):233–46.
38. Roberts JM. Endothelial dysfunction in preeclampsia. *Semin Reprod Endocrinol*. 1998;16(1):5–15. <https://doi.org/10.1055/s-2007-1016248>.
39. Abbott NJ. Evidence for bulk flow of brain interstitial fluid: significance for physiology and pathology. *Neurochem Int*. 2004;45:545–52. <https://doi.org/10.1016/j.neuint.2003.11.006>.
40. Haseloff RF, Dithmer S, Winkler L, Wolburg H, Blasig IE. Transmembrane proteins of the tight junctions at the blood-brain barrier: structural and functional aspects. *Semin Cell Dev Biol*. 2015;38:16–25. <https://doi.org/10.1016/j.semedb.2014.11.004>.
41. Keaney J, Campbell M. The dynamic blood-brain barrier. *FEBS J*. 2015;282:4067–79. <https://doi.org/10.1111/febs.13412>.
42. Daneman R, Prat A. The blood - brain barrier. *Dev Med Child Neurol*. 2015;3:311–4. <https://doi.org/10.1111/j.1469-8749.1961.tb15323.x>.
43. Declèves X, Jacob A, Yousif S, Shawahna R, Potin S, Scherrmann J-M. Interplay of drug metabolizing CYP450 enzymes and ABC transporters in the blood-brain barrier. *Curr Drug Metab*. 2011;12:732–41. <https://doi.org/10.2174/138920011798357024>.
44. Liao MZ, Gao C, Shireman LM, Phillips B, Risler LJ, Neradugomma NK, et al. P-gp/ABCB1 exerts differential impacts on brain and fetal exposure to norbuprenorphine. *Pharmacol Res*. 2017;119:61–71. <https://doi.org/10.1016/j.phrs.2017.01.018>.
45. Warrington JP, Fan F, Murphy SR, Roman RJ, Drummond HA, Granger JP, et al. Placental ischemia in pregnant rats impairs cerebral blood flow autoregulation and increases blood-brain barrier permeability. *Physiol Rep*. 2014;2(8). <https://doi.org/10.14814/phy2.12134> **This manuscript shown evidences of placental-derived molecules that impairs brain circulation.**
46. Clayton AM, Shao Q, Pauw ND, Giambone AB, Granger JP, Warrington JP. Postpartum increases in cerebral edema and inflammation in response to placental ischemia during pregnancy. *Brain Behav Immun*. 2018;70:376–89. <https://doi.org/10.1016/j.bbi.2018.03.028>.
47. Black KD, Horowitz JA. Inflammatory markers and preeclampsia: a systematic review. *Nurs Res*. 2018;67:242–51. <https://doi.org/10.1097/NNR.0000000000000285>.
48. LaMarca BD, Ryan MJ, Gilbert JS, Murphy SR, Granger JP. Inflammatory cytokines in the pathophysiology of hypertension during preeclampsia. *Curr Hypertens Rep*. 2007;9:480–5. <https://doi.org/10.1007/s11906-007-0088-1>.
49. Warrington JP, Drummond HA, Granger JP, Ryan MJ. Placental ischemia-induced increases in brain water content and cerebrovascular permeability: role of TNF $\alpha$ . *Am J Physiol Regul Integr Comp Physiol*. 2015;ajpregu.00372.2015. <https://doi.org/10.1152/ajpregu.00372.2015>.
50. Amburgey OA, Chapman AC, May V, Bernstein IM, Cipolla MJ. Plasma from preeclamptic women increases blood-brain barrier permeability: role of vascular endothelial growth factor signaling. *Hypertension*. 2010;56(5):1003–8. <https://doi.org/10.1161/HYPERTENSIONAHA.110.158931> **This manuscript shown evidences of involvement of VEGFR2 in the blood brain barrier alterations induced by plasma from preeclampsia.**
51. Li X, Han X, Bao J, Liu Y, Ye A, Thakur M, et al. Nicotine increases eclampsia-like seizure threshold and attenuates microglial activity in rat hippocampus through the  $\alpha 7$  nicotinic acetylcholine receptor. *Brain Res*. 1642;2016:487–96. <https://doi.org/10.1016/j.brainres.2016.04.043>.
52. Huang Q, Liu L, Hu B, Di X, Brennecke SP, Liu H. Decreased seizure threshold in an eclampsia-like model induced in pregnant rats with lipopolysaccharide and pentylenetetrazol treatments. *PLoS One*. 2014;9(2):e89333. <https://doi.org/10.1371/journal.pone.0089333>.
53. Eigenmann DE, Xue G, Kim KS, Moses AV, Hamburger M, Oufir M. Comparative study of four immortalized human brain capillary endothelial cell lines, hCMEC/D3, hBMEC, TY10, and BB19, and optimization of culture conditions, for an in vitro blood-brain barrier model for drug permeability studies. *Fluids Barriers CNS*. 2013;1–17.
54. Rahman NA, ANaHM R, Meyding-Lamade U, Craemer EM, Diah S, Tuah AA, et al. Immortalized endothelial cell lines for in vitro blood-brain barrier models: a systematic review. *Brain Res*. 1642;2016:532–45. <https://doi.org/10.1016/j.brainres.2016.04.024>.
55. Dauchy S, Duthel F, Weaver RJ, Chassoux F, Daumas-Duport C, Couraud PO, et al. ABC transporters, cytochromes P450 and their main transcription factors: expression at the human blood-brain barrier. *J Neurochem*. 2008;107(6):1518–28. <https://doi.org/10.1111/j.1471-4159.2008.05720.x>.
56. Duthel F, Jacob A, Dauchy S, Beaune P, Scherrmann JM, Declèves X, et al. ABC transporters and cytochromes P450 in the human central nervous system: influence on brain pharmacokinetics and contribution to neurodegenerative disorders. *Expert Opin Drug*

- Metab Toxicol. 2010;6(10):1161–74. <https://doi.org/10.1517/17425255.2010.510832>.
57. Ohtsuki S, Ikeda C, Uchida Y, Sakamoto Y, Miller F, Glacial F, et al. Quantitative targeted absolute proteomic analysis of transporters, receptors and junction proteins for validation of human cerebral microvascular endothelial cell line hCMEC/D3 as a human blood-brain barrier model. *Mol Pharm*. 2013;10(1):289–96. <https://doi.org/10.1021/mp3004308>.
  58. Bosworth AM, Faley SL, Bellan LM, Lippmann ES. Modeling neurovascular disorders and therapeutic outcomes with human-induced pluripotent stem cells. *Front Bioeng Biotechnol*. 2017;5: 87. <https://doi.org/10.3389/fbioe.2017.00087>.
  59. Nielsen SSE, Siupka P, Georgian A, Preston JE, Tóth AE, Yusof SR, et al. Improved method for the establishment of an in vitro blood-brain barrier model based on porcine brain endothelial cells. *J Vis Exp*. 2017. <https://doi.org/10.3791/56277> **Key paper for understanding characteristics of in vitro model of brain blood barrier based in porcine endothelial cells.**
  60. Smith M, Omid Y, Gumbleton M. Primary porcine brain microvascular endothelial cells: biochemical and functional characterisation as a model for drug transport and targeting. *J Drug Target*. 2007;15: 253–68. <https://doi.org/10.1080/10611860701288539>.
  61. Zhang Y, Li CSW, Ye Y, Johnson K, Poe J, Johnson S, et al. Porcine brain microvessel endothelial cells as an in vitro model to predict in vivo blood-brain barrier permeability. *Drug Metab Dispos*. 2006;34:1–15. <https://doi.org/10.1124/dmd.105.006437> which.
  62. Culot M, Lundquist S, Vanuxeem D, Nion S, Landry C, Delplace Y, et al. An in vitro blood-brain barrier model for high throughput (HTS) toxicological screening. *Toxicol in Vitro*. 2008;22(3):799–811. <https://doi.org/10.1016/j.tiv.2007.12.016>.
  63. Helms HC, Hersom M, Kuhlmann LB, Badolo L, Nielsen CU, Brodin B. An electrically tight in vitro blood-brain barrier model displays net brain-to-blood efflux of substrates for the ABC transporters, P-gp, Bcrp and Mrp-1. *AAPS J*. 2014;16(5):1046–55. <https://doi.org/10.1208/s12248-014-9628-1>.
  64. Thomsen LB, Burkhart A, Moos T. A triple culture model of the blood-brain barrier using porcine brain endothelial cells, Astrocytes and Pericytes. *PLOS ONE*. 2015;10:e0134765. <https://doi.org/10.1371/journal.pone.0134765>.
  65. Helms HC, Waagepetersen HS, Nielsen CU, Brodin B. Paracellular tightness and claudin-5 expression is increased in the BCEC/astrocyte blood-brain barrier model by increasing media buffer capacity during growth. *AAPS J*. 2010;12(4):759–70. <https://doi.org/10.1208/s12248-010-9237-6>.
  66. Torres-Vergara P, Penny J. Pro-inflammatory and anti-inflammatory compounds exert similar effects on P-glycoprotein in blood-brain barrier endothelial cells. *J Pharm Pharmacol*. 2018;70(6):713–22. <https://doi.org/10.1111/jphp.12893>.
  67. Salmeri M, Motta C, Anfuso CD, Amodeo A, Scalia M, Toscano MA, et al. VEGF receptor-1 involvement in pericyte loss induced by Escherichia coli in an in vitro model of blood brain barrier. *Cell Microbiol*. 2013;15(8):1367–84. <https://doi.org/10.1111/cmi.12121>.
  68. Perriere N, Yousif S, Cazaubon S, Chaverot N, Bourasset F, Cisternino S, et al. A functional in vitro model of rat blood-brain barrier for molecular analysis of efflux transporters. *Brain Res*. 2007;1150:1–13. <https://doi.org/10.1016/j.brainres.2007.02.091>.
  69. Forster C, Silwedel C, Golenhofen N, Burek M, Kietz S, Mankertz J, et al. Occludin as direct target for glucocorticoid-induced improvement of blood-brain barrier properties in a murine in vitro system. *J Physiol*. 2005;565(Pt 2):475–86. <https://doi.org/10.1113/jphysiol.2005.084038>.
  70. Alms D, Fedrowitz M, Romermann K, Noack A, Loscher W. Marked differences in the effect of antiepileptic and cytostatic drugs on the functionality of p-glycoprotein in human and rat brain capillary endothelial cell lines. *Pharm Res*. 2014;31(6):1588–604. <https://doi.org/10.1007/s11095-013-1264-4>.
  71. Neuhaus W, Stessl M, Strizsik E, Bennani-Baiti B, Wirth M, Toegel S, et al. Blood-brain barrier cell line PBMEC/C1-2 possesses functionally active P-glycoprotein. *Neurosci Lett*. 2010;469(2):224–8. <https://doi.org/10.1016/j.neulet.2009.11.079>.
  72. Neuhaus W, Plattner VE, Wirth M, Germann B, Lachmann B, Gabor F, et al. Validation of in vitro cell culture models of the blood-brain barrier: tightness characterization of two promising cell lines. *J Pharm Sci*. 2008;97(12):5158–75. <https://doi.org/10.1002/jps.21371>.
  73. Belfort MA, Saade GR, Yared M, Grunewald C, Herd JA, Varner MA, et al. Change in estimated cerebral perfusion pressure after treatment with nimodipine or magnesium sulfate in patients with preeclampsia. *Am J Obstet Gynecol*. 1999;181:402–7. [https://doi.org/10.1016/S0002-9378\(99\)70569-7](https://doi.org/10.1016/S0002-9378(99)70569-7).
  74. Belfort MA, Tooke-Miller C, Allen JC, Dizon-Townson D, Varner MA. Labetalol decreases cerebral perfusion pressure without negatively affecting cerebral blood flow in hypertensive gravidas. *Hypertens Pregnancy*. 2002;21:185–97. <https://doi.org/10.1081/PRG-120015845>.
  75. Belfort MA, Varner MW, Dizon-Townson DS, Grunewald C, Nisell H. Cerebral perfusion pressure, and not cerebral blood flow, may be the critical determinant of intracranial injury in preeclampsia: a new hypothesis. *Am J Obstet Gynecol*. 2002;187:626–34. <https://doi.org/10.1067/mob.2002.125241>.
  76. Van Veen TR, Panerai RB, Haeri S, Singh J, Adusumalli JA, Zeeman GG, et al. Cerebral autoregulation in different hypertensive disorders of pregnancy. *Am J Obstet Gynecol*. 2015;212:513.e1–e7. <https://doi.org/10.1016/j.ajog.2014.11.003>.
  77. Valdeuza JM, Balzer JO, Villringer A, Vogl TJ, Kutter R, Einhaupl KM. Changes in blood flow velocity and diameter of the middle cerebral artery during hyperventilation: assessment with MR and transcranial Doppler sonography. *AJNR Am J Neuroradiol*. 1997;18(10):1929–34.
  78. Williams DS, Detre JA, Leigh JS, Koretsky AP. Magnetic resonance imaging of perfusion using spin inversion of arterial water. *Proc Natl Acad Sci U S A*. 1992;89(1):212–6.
  79. Le Bihan D. Intravoxel incoherent motion imaging using steady-state free precession. *Magn Reson Med*. 1988;7(3):346–51.
  80. Nelander M, Hannsberger D, Sundstrom-Poromaa I, Bergman L, Weis J, Akerud H, et al. Assessment of cerebral perfusion and edema in preeclampsia with intravoxel incoherent motion MRI. *Acta Obstet Gynecol Scand*. 2018;97(10):1212–8. <https://doi.org/10.1111/aogs.13383>.
  81. Jansen JF, Backes WH, Nicolay K, Kooi ME. 1H MR spectroscopy of the brain: absolute quantification of metabolites. *Radiology*. 2006;240(2):318–32. <https://doi.org/10.1148/radiol.2402050314>.
  82. Oberhaensli RD, Galloway GJ, Hilton-Jones D, Bore PJ, Styles P, Rajagopalan B, et al. The study of human organs by phosphorus-31 topical magnetic resonance spectroscopy. *Br J Radiol*. 1987;60(712):367–73. <https://doi.org/10.1259/0007-1285-60-712-367>.
  83. Nelander M, Weis J, Bergman L, Larsson A, Wikstrom AK, Wikstrom J. Cerebral magnesium levels in preeclampsia; a phosphorus magnetic resonance spectroscopy study. *Am J Hypertens*. 2017;30(7):667–72. <https://doi.org/10.1093/ajh/hpx022>.
  84. Nelander M, Wikstrom AK, Weis J, Bergman L, Larsson A, Sundstrom-Poromaa I, et al. Cerebral osmolytes and plasma osmolality in pregnancy and preeclampsia: a proton magnetic resonance spectroscopy study. *Am J Hypertens*. 2018;31(7):847–53. <https://doi.org/10.1093/ajh/hpy019>.
  85. Rutherford JM, Moody A, Crawshaw S, Rubin PC. Magnetic resonance spectroscopy in pre-eclampsia: evidence of cerebral ischaemia. *BJOG*. 2003;110(4):416–23.



86. Sengar AR, Gupta RK, Dhanuka AK, Roy R, Das K. MR imaging, MR angiography, and MR spectroscopy of the brain in eclampsia. *AJNR Am J Neuroradiol*. 1997;18(8):1485–90.
87. Marchi N, Cavaglia M, Fazio V, Bhudia S, Hallene K, Janigro D. Peripheral markers of blood-brain barrier damage. *Clin Chim Acta*. 2004;342(1–2):1–12. <https://doi.org/10.1016/j.cccn.2003.12.008>.
88. Kanner AA, Marchi N, Fazio V, Mayberg MR, Koltz MT, Siomin V, et al. Serum S100 $\beta$ : a noninvasive marker of blood-brain barrier function and brain lesions. *Cancer*. 2003;97:2806–13. <https://doi.org/10.1002/cncr.11409>.
89. Schmidt A, Tort A, Amaral O, Schmidt A, Walz R, Vettorazzi-Stuckzynski J, et al. Serum S100B in pregnancy-related hypertensive disorders: a case-control study. *Clin Chem*. 2004;50:435–8. <https://doi.org/10.1373/clinchem.2003.027391>.
90. Vettorazzi J, Torres FV, de Avila TT, Martins-Costa SH, Souza DO, Portela LV, et al. Serum S100B in pregnancy complicated by preeclampsia: a case-control study. *Pregnancy Hypertens*. 2012;2(2):101–5. <https://doi.org/10.1016/j.preghy.2011.11.004>.
91. Bergman L, Akhter T, Wikstrom AK, Wikstrom J, Naessen T, Akerud H. Plasma levels of S100B in preeclampsia and association with possible central nervous system effects. *Am J Hypertens*. 2014;27(8):1105–11. <https://doi.org/10.1093/ajh/hpu020>.
92. Artunc-Ulkumen B, Guvenc Y, Goker A, Gozukara C. Maternal serum S100-B, PAPP-A and IL-6 levels in severe preeclampsia. *Arch Gynecol Obstet*. 2015;292:97–102. <https://doi.org/10.1007/s00404-014-3610-0>.
93. Chou SHY, Robertson CS. Monitoring biomarkers of cellular injury and death in acute brain injury. *Neurocrit Care*. 2014;21:187–214. <https://doi.org/10.1007/s12028-014-0039-z>.
94. Bergman L, Akerud H. Plasma levels of the cerebral biomarker, neuron-specific enolase, are elevated during pregnancy in women developing preeclampsia. *Reprod Sci*. 2016;23(3):395–400. <https://doi.org/10.1177/1933719115604732>.
95. Bergman L, Akerud H, Wikström AK, Larsson M, Naessen T, Akhter T. Cerebral biomarkers in women with preeclampsia are still elevated 1 year postpartum. *Am J Hypertens*. 2016;29:1374–9. <https://doi.org/10.1093/ajh/hpw097>.
96. Bogoslovsky T, Gill J, Jeromin A, Davis C, Diaz-Arrastia R. Fluid biomarkers of traumatic brain injury and intended context of use. *Diagnostics*. 2016;6:1–22. <https://doi.org/10.3390/diagnostics6040037>.
97. Randall J, Mörtberg E, Provuncher GK, Fournier DR, Duffy DC, Rubertsson S, et al. Tau proteins in serum predict neurological outcome after hypoxic brain injury from cardiac arrest: results of a pilot study. *Resuscitation*. 2013;84:351–6. <https://doi.org/10.1016/j.resuscitation.2012.07.027>.
98. Evers KS, Atkinson A, Barro C, Fisch U, Pfister M, Huhn EA, et al. Neurofilament as neuronal injury blood marker in preeclampsia. *Hypertension*. 2018;71(6):1178–84. <https://doi.org/10.1161/HYPERTENSIONAHA.117.10314>.
99. Bergman L, Zetterberg H, Kaihola H, Hagberg H, Blennow K, Akerud H. Blood-based cerebral biomarkers in preeclampsia: plasma concentrations of NfL, tau, S100B and NSE during pregnancy in women who later develop preeclampsia - A nested case control study. *PLoS One*. 2018;13(5):e0196025. <https://doi.org/10.1371/journal.pone.0196025> **Cerebral biomarkers are increased in preeclampsia, reinforcing cerebral involvement.**

**Publisher's Note** Springer Nature remains neutral with regard to jurisdictional claims in published maps and institutional affiliations.